

## Parkinsonism as a Manifestation of Neuropsychiatric Systemic Lupus Erythematosus: A Case Report and Literature Review

Qi TANG,<sup>1</sup> Jing WANG,<sup>2</sup> Jinwei CHEN,<sup>1</sup> Xi XIE,<sup>1</sup> Jing TIAN<sup>1</sup>

<sup>1</sup>Department of Rheumatology and Immunology, The Second Xiangya Hospital, Central South University, Changsha, China

<sup>2</sup>Department of Rheumatology and Immunology, First People's Hospital Of Yunnan Province, Yunnan, China

### ABSTRACT

Involvement of the central nervous system in systemic lupus erythematosus has been well documented. Parkinsonism as a manifestation of central nervous system lupus is rare. In this article, we report a 17-year-old girl who developed parkinsonism within one month of the onset of systemic lupus erythematosus, and presented with expressionless facies, bradykinesia, marked rigidity, and hypermyotonia. Magnetic resonance imaging showed abnormality in bilateral basal ganglia, external capsule, insular lobe, and lateral hippocampus symmetrically. Methylprednisolone pulse therapy, intravenous cyclophosphamide, and intrathecal injection of methotrexate plus dexamethasone were prescribed. Two months later, the patient returned with complete clinical recovery of neuropsychiatric symptoms and signs.

**Keywords:** Cyclophosphamide; glucocorticoid; methotrexate; neuropsychiatric systemic lupus erythematosus; parkinsonism.

Systemic lupus erythematosus (SLE) is a chronic autoimmune disease. Neuropsychiatric systemic lupus erythematosus (NPSLE) is a subtype of SLE specifically involved in neurologic manifestations usually observed in central, peripheral, and autonomic nervous systems and sometimes with psychiatric disorders.<sup>1</sup> Movement disorders such as chorea, ataxia, and hemiballismus have been described in the American College of Rheumatology classification of NPSLE.<sup>2</sup> However, parkinsonism, as a movement disorder, is an extremely rare manifestation of NPSLE. Here, we report a patient of NPSLE with parkinsonism.

### CASE REPORT

A 17-year-old girl was admitted to our hospital after one month of fever, hand erythema, and arthralgia. There were no significant findings in her personal or family history. Results from

blood test showed leucopenia (white blood cell  $2.7 \times 10^9/L$ ); positive antinuclear antibody (1:1000), anti-double stranded (ds) DNA, anti-Sjögren syndrome A antigen, anti-Sjögren syndrome B antigen, and anti-ribosome P protein; negative antiphospholipid antibody, anti-beta2GP1 antibody, and anti-neutrophil cytoplasmic antibodies (low complement 3 (0.31 g/L) and high erythrocyte sedimentation rate (89 mm/h). Urine test showed no hematuria or proteinuria. According to the 1982 revised criteria for the classification of SLE, she was diagnosed with SLE. The Systemic Lupus Erythematosus Disease Activity Index score was 16. She was administered with intravenous methylprednisolone (80 mg/day, her weight was 50 kg) for three consecutive days, followed by intravenous methylprednisolone (40 mg/day) and oral hydroxychloroquine (200 mg/day). Six days later, her temperature returned to normal, erythema almost disappeared, and arthralgia was significantly relieved. However,

**Received:** October 05, 2014 **Accepted:** March 14, 2015 **Published online:** June 13, 2015

**Correspondence:** Jing Tian, MD. Department of Rheumatology and Immunology, The Second Xiangya Hospital, Central South University, 410011 Changsha, China.  
Tel: +86 136 37 31 21 58 e-mail: yintianm@126.com

©2015 Turkish League Against Rheumatism. All rights reserved.

during this one-week period, she developed a progressive slowdown of motor response, movement, thinking, speech, and reaction to stimuli. She did not complain of any limb weakness or numbness, giddiness, diplopia, tinnitus, urinary or bowel dysfunction. Neurological examinations showed that she was fully oriented with no evidence of cognitive dysfunction, aphasia, paresthesia, meningism, lateralizing neurological deficits, or cranial nerve palsies. With disease progression, she developed obvious expressionless face, bradykinesia, marked rigidity, and hypermyotonia in her extremities. She also had a festinating gait with only slight arm swing, and her gaits turned and started in hesitation but without rest or action tremor.

Head magnetic resonance imaging showed symmetrical long T<sub>1</sub> signal, slight long T<sub>2</sub> signal, and high T<sub>2</sub> flair signal in bilateral basal ganglia, hippocampus, insular lobe, and subcortex of frontal gyrus rectus. Bilateral external capsule showed long T<sub>1</sub> signal, long T<sub>2</sub> signal, and high T<sub>2</sub> flair signal (Figure 1). Enhanced magnetic resonance imaging showed a slightly increased signal intensity of bilateral basal ganglia. Lumbar

puncture showed that the cerebrospinal fluid (CSF) was colorless and transparent with CSF pressure at 120 mmH<sub>2</sub>O. Biochemical test of CSF showed normal levels of protein (175 mg/L), glucose (3.1 mmol/L), lactate dehydrogenase, chloride, and adenosine deaminase, but a slight elevation of white blood cells ( $25 \times 10^6/L$ ). CSF smear, culture, Gram staining, acid-fast staining, tuberculosis DNA, virus antibody test, and fungal test were all negative. Autoantibodies to dsDNA and ribosomal P protein were positive in the CSF, but anti-phospholipid, anti-beta2GPI, anti-neuronal, anti-gliar fibrillary acidic protein, anti-endothelial cell, and anti-N-methyl-D-aspartate antibodies were negative. Since none of the drugs administered appeared to have potential side effect of parkinsonism and no other causes of parkinsonism could be recognized for this particular patient, she was considered to have NPSLE.

High dose intravenous methylprednisolone (500 mg/day) was prescribed for three days followed by oral prednisolone (1 mg/kg/day), and intravenous cyclophosphamide (600 mg/m<sup>2</sup> body surface



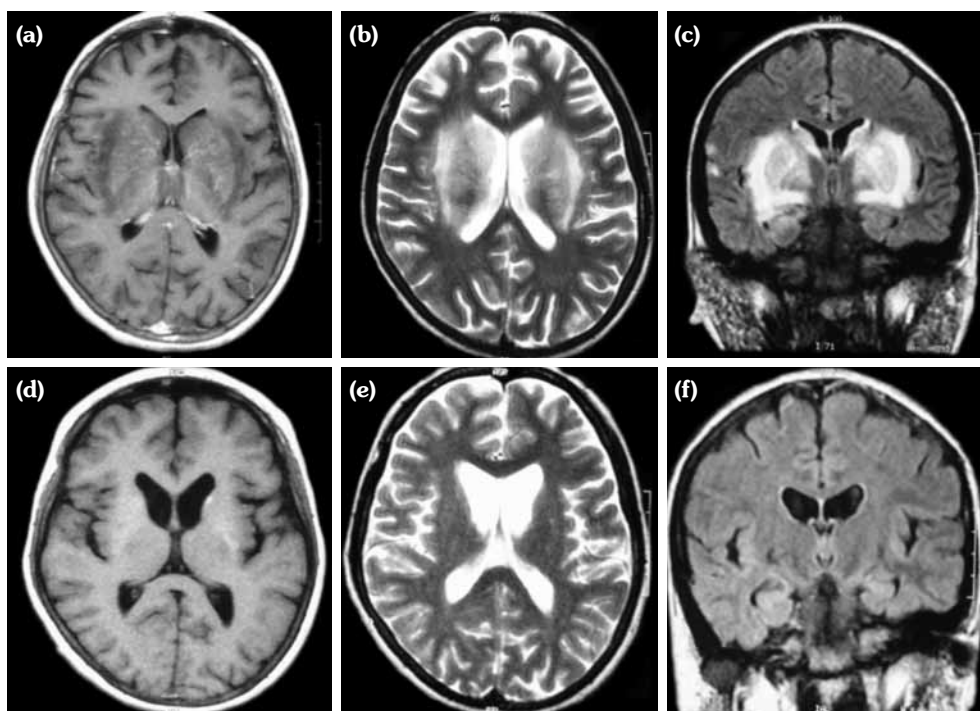

**Figure 1.** (a-c) Magnetic resonance imaging of the head showed symmetrical lesions in bilateral basal ganglia, hippocampus, insular lobe, and subcortex of frontal gyrus rectus. (d-f) Magnetic resonance imaging of the head was normal at patient's nine-month follow-up.

area) was prescribed once. Intrathecal injection of methotrexate (MTX) (10 mg) and dexamethasone (DXM) (10 mg) were applied once a week for two weeks. After these treatments, the patient showed steady improvements in her gait, speech and movements. Two weeks later, her blood showed normal level of complement 3 (0.84 g/L) and erythrocyte sedimentation rate (18 mm/h). She was discharged on maintenance of oral prednisolone (30 mg/day), oral hydroxychloroquine (200 mg/day), and intravenous cyclophosphamide (800 mg/month). At the patient's two-month follow-up visit, we noticed that she had normal facial expression, speech, movement, and gait. Complement 3 (0.86 g/L) and erythrocyte sedimentation rate (12 mm/h) remained normal and the titer of antinuclear antibody decreased to 1:40. The Systemic Lupus Erythematosus Disease Activity Index was reevaluated with a score of 0. Patient was still in remission at nine-month follow-up, and her head magnetic resonance imaging was normal (Figure 1).

## DISCUSSION

Neuropsychiatric systemic lupus erythematosus associated parkinsonism was first described by Seminario and Pesano in 1930.<sup>3</sup> Since then, only about 30 NPSLE cases with parkinsonism have been reported to date (Table 1).<sup>3-19</sup> Autoantibodies and immune-mediated vasculopathy was suggested in the pathogenesis of parkinsonism in NPSLE.<sup>20</sup> Kunas et al.<sup>4</sup> found antibodies to dopaminergic cells in serum from the NPSLE patients manifested with parkinsonism. They concluded that anti-dopamine antibodies could be specific to NPSLE patients with parkinsonism. However, to our knowledge, there are no controlled trials of any treatment for NPSLE with parkinsonism. Improvements have been reported in those patients treated with combination of steroids and cyclophosphamide, with or without anti-parkinsonian drugs.<sup>10</sup> In two cases, intravenous injection of immunoglobulins appeared to be effective after methylprednisolone and cyclophosphamide failed.<sup>11</sup> Intrathecal injection of MTX plus DXM, which was assumed to enhance

**Table 1.** Summary of cases of reported neuropsychiatric systemic lupus erythematosus patients with parkinsonism

Author	Age/gender	EEG	MRI	SPECT	Treatment	Outcome
Seminario and Pessano <sup>3</sup>	17/M	N	N	N	N	Death
Seminario and Pessano <sup>3</sup>	19/F	N	N	N	N	Death
Seminario and Pessano <sup>3</sup>	30/F	N	N	N	N	Death
Seminario and Pessano <sup>3</sup>	23/F	N	N	N	N	Death
Kunas et al. <sup>4</sup>	34/F	N	-	+	APD	Improvement
Poch <sup>5</sup>	21/F	N	N	N	N	N
Poch <sup>5</sup>	43/F	N	N	N	N	N
Poch <sup>5</sup>	27/F	N	N	N	G	Improvement
Poch <sup>5</sup>	28/F	N	N	N	N	N
Willoughby et al. <sup>6</sup>	30/M	+	N	N	G	Death
Yancey et al. <sup>7</sup>	N	+	N	N	N	N
Yancey et al. <sup>7</sup>	16/F	+	N	N	N	Improvement
Nagaoka et al. <sup>8</sup>	35/F	N	N	N	G+APD	Improvement
García-Moreno and Chacón <sup>9</sup>	15/F	-	-	N	APD+G+surgery	Improvement
Khubchandani et al. <sup>10</sup>	12/F	+	+	+	G+Cy+APD	Recovery
Kwong et al. <sup>11</sup>	9/F	+	+	+	G+Cy+IgG	Recovery
Kwong et al. <sup>11</sup>	12/F	+	+	+	G+Cy+IgG,	Recovery
Shahar et al. <sup>12</sup>	15/F	+	-	+	APD	Recovery
Shahar et al. <sup>12</sup>	16/F	+	-	+	APD	Improvement
Shahar et al. <sup>12</sup>	12/F	+	N	N	APD	N
Miyoshi et al. <sup>13</sup>	42/F	-	-	N	G	Improvement
Osawa et al. <sup>14</sup>	31/F	+	-	N	G+PP+APD+Cy	Improvement
Lim et al. <sup>15</sup>	24/M	N	+	N	G+Cy	Improvement
Chaco'n et al. <sup>16</sup>	16/F	-	-	N	APD	Improvement
Tan et al. <sup>17</sup>	57/F	N	+	N	G+Cy	Improvement
Lee PH et al. <sup>18</sup>	43/F	N	-	+	G+APD	Recovery
Orta Daniel and Ulises <sup>19</sup>	45/F	N	+	N	APD	Improvement
<i>Our case</i>	17/F	N	+	N	G+Cy+IT injection	Recovery

EEG: Electroencephalogram; MRI: Magnetic resonance imaging; SPECT: Single-photon emission computerized tomography; N: Not done or not testable; +: Present or abnormal; -: Normal or absent; APD: Antiparkinsonian drugs; G: Glucocorticoids; Cy: cyclophosphamide; IgG: Immunoglobulin G; PP: Plasmapheresis; IT: Intrathecal.

the immunosuppressive effects but reduce side effects, has been shown to improve the outcomes of NPSLE patients without parkinsonism.<sup>21</sup> To our knowledge, our patient was the first NPSLE patient with parkinsonism reported to accept intrathecal injection of MTX plus DXM and obtain a satisfactory outcome. Although there was no control in our therapeutic regimen, results from this particular case support the notion that intrathecal injection of MTX and DXM, plus high dose intravenous methylprednisolone and cyclophosphamide for NPSLE patients with parkinsonism may be a plausible therapeutic strategy.

#### Declaration of conflicting interests

The authors declared no conflicts of interest with respect to the authorship and/or publication of this article.

#### Funding

The authors received no financial support for the research and/or authorship of this article.

## REFERENCES

- Bruns A, Meyer O. Neuropsychiatric manifestations of systemic lupus erythematosus. *Joint Bone Spine* 2006;73:639-45.
- The American College of Rheumatology nomenclature and case definitions for neuropsychiatric lupus syndromes. *Arthritis Rheum* 1999;42:599-608.
- Seminario C, Pesano J. Cuatro casos clinicos de lupus eritematoso agudo. *Sem Med (B Air)* 1930;2:721-30.
- Kunas RC, McRae A, Kesselring J, Villiger PM. Antidopaminergic antibodies in a patient with a complex autoimmune disorder and rapidly progressing Parkinson's disease. *J Allergy Clin Immunol* 1995;96:688-90.
- Poch GF. Enfermedades del colágeno. Manifestaciones neurológicas, musculares y psiquiátricas. Buenos Aires: López Libreros Editores SRL; 1960.
- Willoughby EO, Cardon L, Rubnitz ME. Clinicopathological conference: psychotic episodes, meningitis, and chest pain. *Postgrad Med* 1964;35:318-26.
- Yancey CL, Doughty RD, Athreya BH. Central nervous system involvement in childhood systemic lupus erythematosus. *Arthritis Rheum* 1981;24:1389-5.
- Nagaoka S, Kato K, Ishigatsubo Y, Chiba J, Sakamoto H, Nose K, et al. A case of systemic lupus erythematosus with akinesia, muscle rigidity and neurogenic bladder. *Ryumachi* 1984;24:382-8.
- García-Moreno JM, Chacón J. *Mov Disord* 2002;17:1329-35.
- Khubchandani RP, Viswanathan V, Desai J. Unusual neurologic manifestations (I): Parkinsonism in juvenile SLE. *Lupus* 2007;16:572-5.
- Kwong KL, Chu R, Wong SN. Parkinsonism as unusual neurological complication in childhood systemic lupus erythematosus. *Lupus* 2000;9:474-7.
- Shahar E, Goshen E, Tauber Z, Lahat E. Parkinsonian syndrome complicating systemic lupus erythematosus. *Pediatr Neurol* 1998;18:456-8.
- Miyoshi Y, Atsumi T, Kitagawa H, Ogura N, Amasaki Y, Tsutsumi A, et al. Parkinson-like symptoms as a manifestation of systemic lupus erythematosus. *Lupus* 1993;2:199-201.
- Osawa H, Yamabe H, Kaizuka M, Tamura N, Tsunoda S, Shirato KI, et al. Systemic lupus erythematosus associated with transverse myelitis and parkinsonian symptoms. *Lupus* 1997;6:613-5.
- Lim SM, Oldfield M, Abbott RJ. Systemic lupus erythematosus presenting with steroid-responsive parkinsonism and post-hemiplegic dystonia. *Eur J Neurol* 1998;5:309-312.
- Chacón J, García-Moreno JM, Valencia J, Redondo L, Alegre S, Castro A, et al. Parkinson disease of juvenile onset with systemic lupus erythematosus in a pre-symptomatic stage. *Rev Neurol* 1999;29:725-7. [Abstract]
- Tan EK, Chan LL, Auchus AP. Reversible parkinsonism in systemic lupus erythematosus. *J Neurol Sci* 2001;193:53-7.
- Lee PH, Joo US, Bang OY, Seo CH. Basal ganglia hyperperfusion in a patient with systemic lupus erythematosus-related parkinsonism. *Neurology* 2004;63:395-6.
- Orta Daniel SJ, Ulises RO. Stroke of the substance nigra and parkinsonism as first manifestation of systemic lupus erythematosus. *Parkinsonism Relat Disord* 2008;14:367-9.
- Efthimiou P, Blanco M. Pathogenesis of neuropsychiatric systemic lupus erythematosus and potential biomarkers. *Mod Rheumatol* 2009;19:457-68.
- Valesini G, Priori R, Francia A, Balestrieri G, Tincani A, Airo P, et al. Central nervous system involvement in systemic lupus erythematosus: a new therapeutic approach with intrathecal dexamethasone and methotrexate. *Springer Semin Immunopathol* 1994;16:313-21.